

Typical & Atypical Images of the Lyme Rash (erythema migrans)



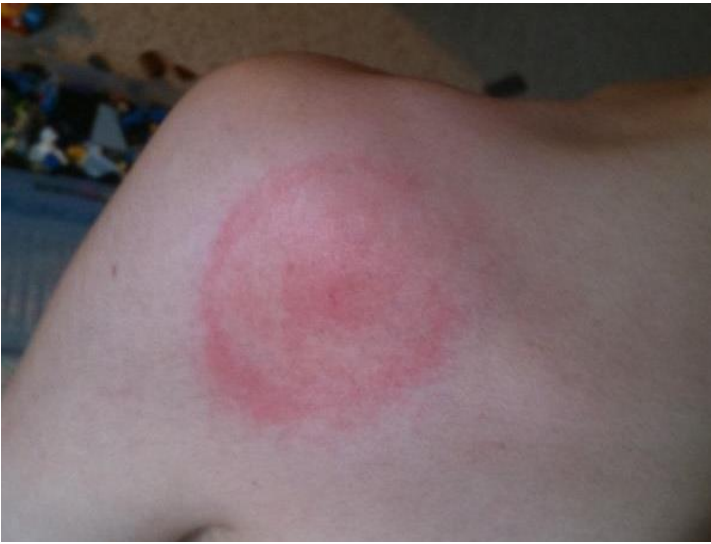

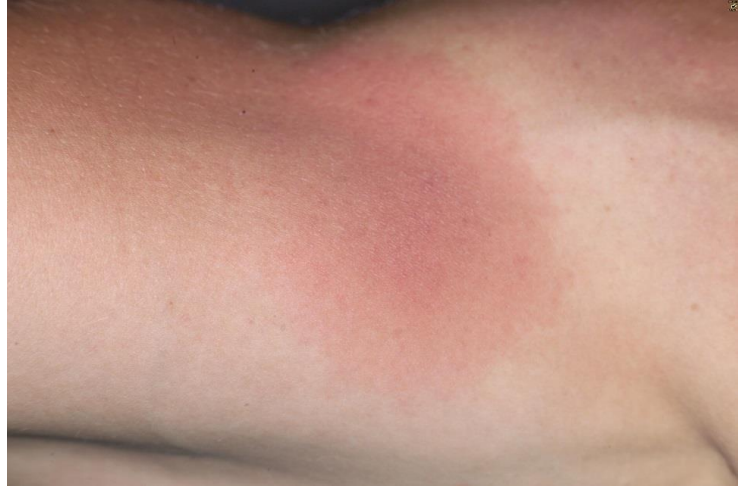

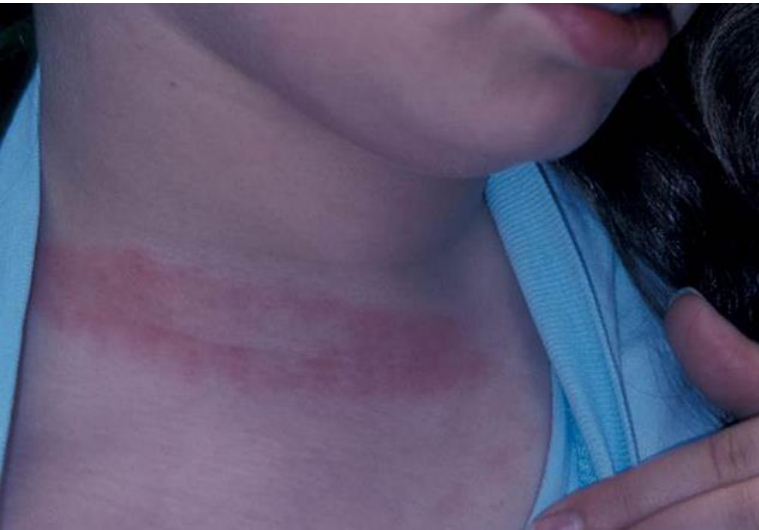

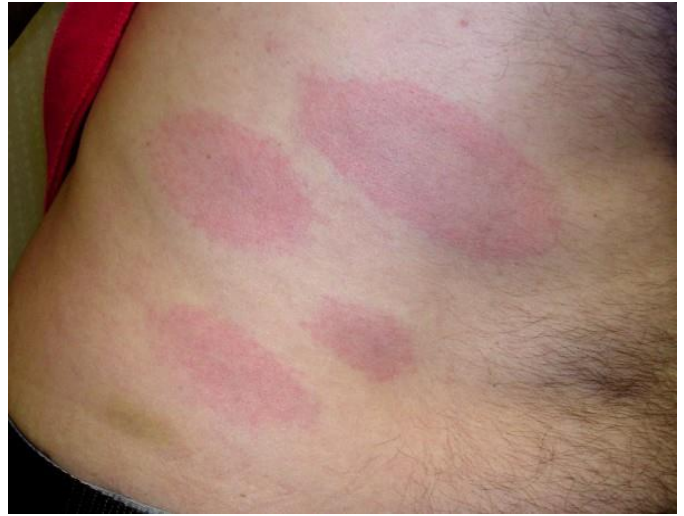

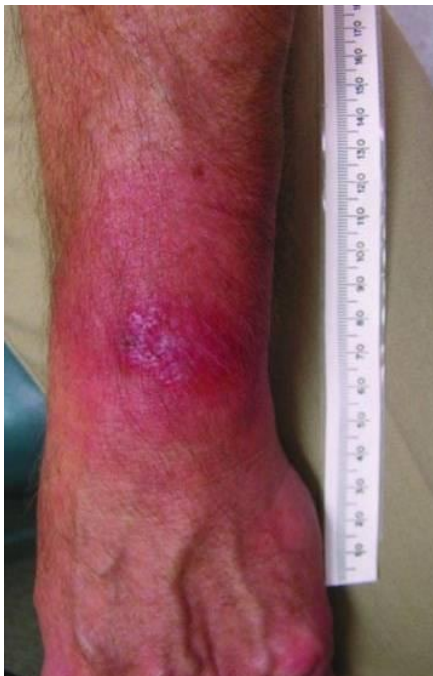

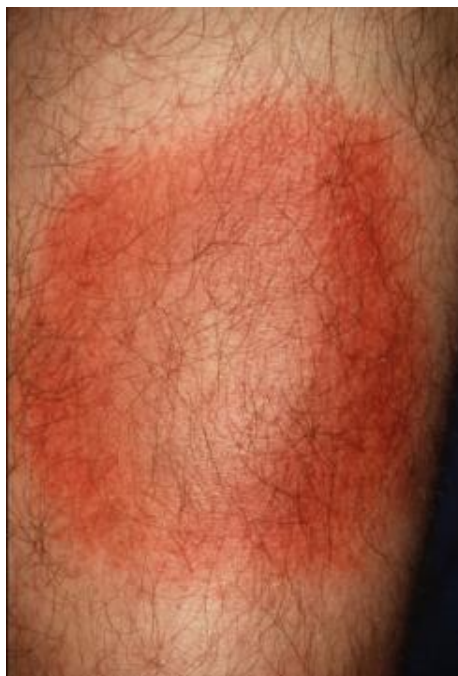

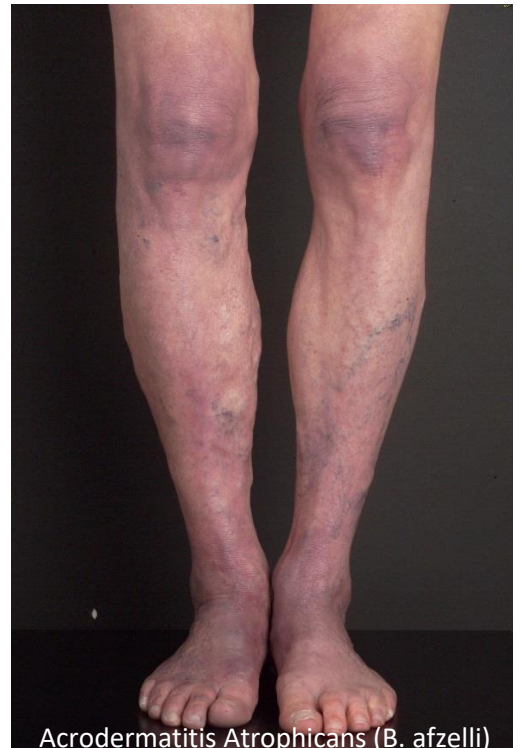

Acrodermatitis Atrophicans (B. afzelli)

Photos courtesy of the Lyme & Tick Borne Diseases Research Center at Columbia University and Brian Fallon, MD, John Aucott, MD, Steven Schutzer, MD, Elisabeth Aberer, MD and Andrea Gaito, MD. www.columbia-lyme.org
Poster creation supported by Grant from the Lyme Disease Association, Inc. <http://www.LymeDiseaseAssociation.org>
2012, 2014 © Rash poster may only be printed in its entirety, for free distribution only.